Case report-Olgu sunumu

Granular cell tumor of the esophagus

Özofagus yerleşimli granüler hücreli tümör

Mete Akın*, Mehmet İşler, Gökhan Aksakal, Nermin Karahan, Yıldıran Songür

Department of Gastroenterology (M. Akın, MD, M. İşler, MD, G. Aksakal, MD, Y. Songür, MD), Department of Pathology (N. Karahan, MD), Süleyman Demirel University School of Medicine, TR-32100 Isparta

Abstract

Granular cell tumors are rare lesions and only 4-6% of cases were located in gastrointestinal system. Approximately one third of these cases occur in the esophagus. They are usually small and asymptomatic lesions and malignancy rate is approximately 2-4%. They are usually detected incidentally, however may be cause some nonspesific symptoms in patients. Altough endoscopic follow up is sufficient for small and asymptomatic tumors, surgical or endoscopic resection is recommended in symptomatic patients and lesions with malign potential. We report here in, a case of granular cell tumor, wich was detected in distal esophagus on upper gastrointestinal tract endoscopy and resected by endoscopic polipectomy, in a patient with nonspesific dyspeptic complaints.

Keywords: Granular cell tumor, esophagus, endoscopic polypectomy

Özet

Granüler hücreli tümörler nadir lezyonlardır ve vakaların sadece % 4-6'sı gastrointestinal sistemde lokalize olur. Bunlarında yaklaşık üçte biri özofagusta ortaya çıkar. Genellikle küçük ve asemptomatik lezyonlardır ve malignite oranları yaklaşık %2-4 arasındadır. Genellikle tesadüfen saptanırlar ancak bazı nonspesifik semptomalara da sebep olabilirler. Küçük ve asemptomatik lezyonlarda endoskopik izlem yeterli olabilirken semptomatik hastalarda ve malignite potansiyeli olan lezyonlarda cerrahi veya endoskopik rezeksiyon önerilmektedir. Bu yazıda, nonspesifik dispeptik yakınmalar nedeniyle tetkik edilen, üst gastrointestinal sistem endoskopisinde distal özofagusta submukozal polipoid lezyon tespit edilerek endoskopik polipektomi ile rezeksiyon uygulanan ve granüler hücreli tümör 5 tanısı konulan bir vaka bildiriyoruz.

Anahtar sözcükler: Granüler hücreli tümör, özofagus, endoskopik polipektomi

Geliş tarihi/Received: January 17, 2011; Kabul tarihi/Accepted: April 11, 2011

*Corresponding author:

Mete Akın, MD, Gastoentereoloji Anabilim Dalı, Süleyman Demirel Üniversitesi Tıp Fakültesi, TR-32100 Isparta. E-mail: drmeteakin@hotmail.com

Introduction

Granular cell tumors (GCT) were initially described by Abrikossoff in 1926 [1]. Most of these neoplasms are generally located in tongue, oral mucosa, skin and subcutanues tissue, however, they can be detected in different parts of body such as respiratory tract, biliary tract, breast, external genitalia, cranial and peripheral nerves. They are generally benign and asymptomatic lesions and malignancy rate is approximately 2-4%. The tumor has been rarely seen in gastrointestinal (GI) tract and approximately one third of these cases occur in the esophagus. They are usually located in the distal part of esophagus [2-4]. Nonspesific symptoms such as epigastric pain, dyspepsia, nausea and vomiting can be observed in some patients [5, 6].

We report here in, a case of granular cell tumor of esophagus with complaints of epigastric pain, nausea and vomiting, wich was detected in distal esophagus on upper gastrointestinal tract endoscopy and resected by endoscopic polipectomy.

Case report

Thirty-four year old women applied to gastroenterology clinic with nausea, vomiting and epigastric pain for four months. She has no any diseases in her history and she has been used esomeprazole 40 mg once in a day for dyspeptic complaints. Her physical examination and laboratory findings were normal. Upper GI endoscopy was performed to evaulate these complaints. Yellowish-white polypoid lesion in distal esophagus at the 37th cm from incisors, covered by normal mucosa and approximately 6-7 mm in diameter, antral polyp and antral gastritis were detected in upper GI endoscopy (Figure 1). Endoscopic polypectomy was performed to polypoid lesions in the esophagus and antrum. Histopathology of antral polyp was reported as hyperplastic polyp. Tumoral lesion, which was regular and growth with nodulary patern under the stratified squamos epithelium was detected on the histologic examination of esophageal polypoid lesion. Tumoral cells seen as uniform, with normochromatic nucleus and wide granulary pink cytoplasm. Tumor cells showed periodic acid-Schiff [PAS] positivity in their cytoplasm and immunoreactivity for \$100 protein and vimentin [Figure 2, 3]. C-Kit, CD34, smooth muscle actin (SMA), desmin and HM45 were negative on immunohistochemical assessment. Due to this findings, lesion was reported as granular cell tumor. Two monhts after the excision of lesion, upper GI endoscopy and endoscopic ultrasonography (EUS) were performed and not detected recurrens or any other pathology. Granular cell tumors has been usually seen at had and neck regions and only 4-6% of cases were located in GI system [7]. Approximately one third of these cases occur in the esophagus [2, 4]. GCTs generally shows a female predominance, however, esophageal GCTs are frequently observed in men [7, 8]. Distal esophageal lesions may be cause of symptoms such as regurgitation, epigastric pain and discomphort due to affect on esophageal motility. GCTs are also may cause nonspesific symptoms such as nausea, vomiting, epigastric pain and dyspepsia as in our case, however, they are usually detected incidentally. [5, 6, 9, 10]. The endoscopic appearance of GCT is usually a vellowish submucosal lesion covered by normal appearing mucosa and less then 20 mm as in our case. In Kaplan's report, endoscopic appearance of tumor was described as aphteus lesion [10]. GCTs are usually solitary lesion localized in distal esophagus, however, multifocal GCTs have been reported as well [9, 11]. The most characteristic histologic feature of these lesions is innumerable fine cytoplasmic granules and diffuse PAS positivity of the cytoplasm. They show immunreactivity for S-100 protein, vimentin, neuron-spesific enolase [NSE], CD68 and CD57 [12-15]. PAS, S-100 and vimentin positivity were reported in our case. GCTs are generally benign lesions and malignancy rate is reorted as approximately 2-4% [12, 16]. The proposed histologic criteria of malignancy of GCTs include tumor necrosis, tumor cell spindling, large nucleoli, increased mitotic activity, high nuclear to cytoplasmic ratio, and pleomorphism. Tumors fulfilling at least 3 of these criteria are classified as malignant [17]. Local recurrence following treatment, rapid and recent growth exceeding 4 cm and infiltrative growth pattern should be considered as possibility of malignancy [18, 19]. Periodic endoscopic monitoring is sufficient for small and asymptomatic lesion. Surgical and endoscopic resection are recommended for lesions which was causing dysphagia, greater than 1 cm, showing rapid growth, transmural infiltration and suspicion of malignancy [5, 6, 20, 21]. EUS is helpful for detection of localisation of tumor, involvement of lypmh-node and therapeutic evaluation. Lesions which was limited in the submucosa without involvement of muscularis propria can be resected by endoscopic polypectomy [22]. In a study by Yasuda et al. [23] reported that, criteria for endoscopic resection are small tumor size (< 20 mm), tumor unatteched to the muscularis propria and absence of malignity criteria. Excision by biopsy forceps or endoscopic polypectomy is more available procedure for small lesions and has a low cost [15, 22]. Laser and diatherapy loop are new therapeutic options, however, laser treatment is expensive and not always available and diatherapy loop has a high risk of perforation [23, 24]. In our case, lesion was resected by endoscopic polipectomy without preevaluation with EUS or biopsy, because it was firstly considered as a polyp, and no any

complication was observed. It was reported that, recurrence has not been observed after the surgical or endoscopic excision in a follow-up period ranging from 6 months to 5 years [3, 20, 22, 24, 26]. There was no recurrence in our case, on the control upper GI endoscopy which was performed 2 months after the excision of lesion. In addition, EUS was performed to evaluate submucosal pathology, infiltration and lymph-nodes, but no any patohology was detected in the esophageal wall or lymph-nodes. Due to this findings lesion was considered as benign and endoscopic monitoring was planned. The coexistence of benign GCT with esophageal squamous carcinoma or, bronchial, gastric and mamarian adenocarcinomas have been reported, altough there is no any research which was evaluated real possible association and contributing factors [15]. Laboratory findings, abdominal ultrasonography, colonoscopy and chest X-ray were normal in our patient.

In conclusion, GCT should be taken into consideration in the differential diagnosis of polypoid or small submucosal nodulary lesion which was detected in the esophagus. Small and asymptomatic lesions can be safely follow-up periodically with endoscopy, however lesions with rapid and infilrative pattern of growth and local recurrens shoul be evaluated carefully because of malign potential. Patients should be assessed about coexistence with other malign dieases.

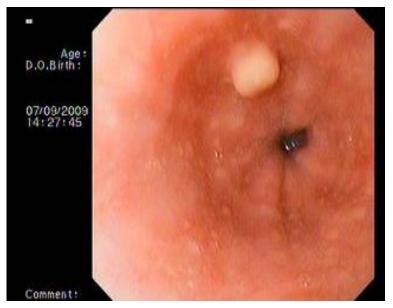

Figure 1. Uper GI endoscopy shows approximately 6-7 mm in diameter, yellowish, nodulary/polypoid lesion located in the distal esophagus, impressed into the submucosa.

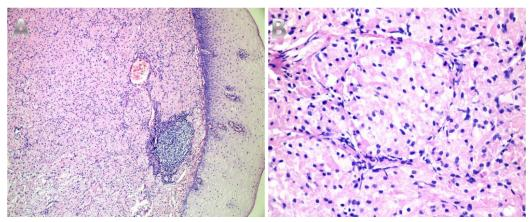

Figure 2. Granular cell tumor. Low power view of the tumor with overlying squamous epithelium, H&E x100 [A]. High power view of the tumor showing innumerable fine cytoplasmic granules, H&E x400 [B].

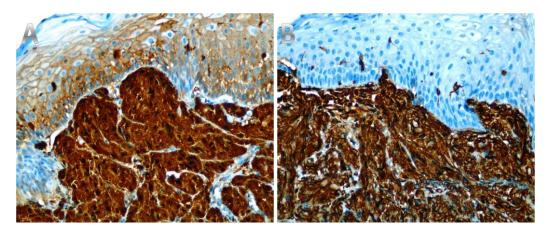

Figure 3. Immunohistochemical S-100 [A] and Vimentin [B] positivity of the neoplastic cells in granular cell tumor, x400 [DAB].

References

- 1. Abrikossoff A. Uber Myome, ausgehend von der quergestreiften willkurlichen Muskulatur. Virchows Arch Pathol Anat 1926; 260: 215-33.
- 2. Lack EE, Worsham GF, Callihan MD, Crawford BE, Klappenbach S, Rowden G, Chun B. Granular cell tumor: a clinicopathologic study of 110 patients. J Surg Oncol 1980; 13: 301-16.
- 3. M orrison JG, Gray GF Jr, Dao AH, Adkins B Jr. Granular cell tumors. Am Surg 1987; 53: 156-60.
- 4. Johnston MJ, Helwig EB. Granular cell tumors of the gastrointestinal tract and perianal region: a study of 74 cases. Dig Dis Sci 1981; 26: 807-16.
- 5. Orlowska J, Pachlewski J, Gugulski A, Butruk E. A conservative approach to granular cell tumors of the esophagus: four case reports and literature review. Am J Gastroenterol 1993; 88: 311-5.
- 6. Brady PG, Nord HJ, Connar RG. Granular cell tumor of the esophagus: natural history, diagnosis, and therapy. Dig Dis Sci 1988; 33: 1329-33.
- 7. Parfitt JR, McLean CA, Joseph MG, Streutker CJ, Al-Haddad S, Driman DK. Granular cell tumours of the gastrointestinal tract: expression of nestin and clinicopathological evaluation of 11 patients. Histopathology 2006; 48: 424-30.
- 8. Billeret Lebranchu V. [Granular cell tumor Epidemiology of 263 cases]. Arch Anat Cytol Pathol 1999; 47: 26-30.
- 9. Perçinel S, Savaş B, Yılmaz G, Erinanç H, Küpana Ayva S, Bektaş M, Ensari A. Granular cell tumor of the esophagus: three case reports and review of the lithetarure. Turk J Gastroenterol 2008; 19: 184-8.
- 10. Kaplan S, Dağlı AF, Özercan İH, Bahçecioğlu İH. Özofagus yerleşimli granüler hücreli tümör: Olgu sunumu. F.Ü. Sağlık Bil. Dergisi 2004: 18; 247-49.
- 11. David O, Jakate S. Multifocal granular cell tumor of the esophagus and proximal stomach with infiltrative pattern: a case report and review of the literature. Arch Pathol Lab Med 1999; 123: 967-73.
- 12. Ordonez NG, Mackay B. Granular cell tumor: a review of the pathology and histogenesis. Ultrastruct Pathol 1999; 23: 207-22.
- 13. Mazur M, Shultz JJ, Myers JL. Granular cell tumor: immunohistochemical analysis of 21 benign tumors and one malignant tumor. Arch Pathol Lab Med 1990; 114: 692-6.
- 14. Narra SL, Tombazzi C, Datta V, Ismail MK. Granular cell tumor of the esophagus: report of five cases and review of the litherature. Am J Med Sci 2008; 335: 338-41.
- 15. De Rezende L, Lucendo AJ, Alvarez-Argüelles H. Granular cell tumors of the

esophagus: report of five cases and review of diagnostic and therapeutic techniques. Dis Esophagus 2007; 20: 436-43.

- Ordonez NG. Granular cell tumor: a review and update. Adv Anat Pathol 1999;
 6: 186-203.
- 17. Fanburg-Smith JC, Meis-Kindblom JM, Fante R, Kindblom LG. Malignant granular cell tumor of soft tissue: diagnostic criteria and clinicopathologic correlation. Am J Surg Pathol 1998; 22: 779-94.
- 18. Klima M, Peters J. Malignant granular cell tumor. Arch Pathol Lab Med 1987; 111: 1070-3.
- Jardines L, Cheung L, LiVolsi V, Hendrickson S, Brooks JJ. Malignant granular cell tumors: report of a case and review of the literature. Surgery 1994; 116: 49-54.
- Giacobbe A, Facciorusso D, Conoscitore P, Spirito F, Squillante MM, Bisceglia M. Granular cell tumor of the esophagus. Am J Gastroenterol 1988; 83: 1398-400.
- 21. Brandimarte G, Tursi A, Vittori I, Monardo E. Granular cell tumour of the oesophagus: a rare cause of dysphagia with differential diagnosis of oesophageal neoplastic lesions. Digest Liver Dis 2000; 32: 803-6.
- 22. Tada S, Iida M, Yao T, Miyagahara T, Hasuda S, Fujishima M. Granular cell tumor of the esophagus: endoscopic ultrasonographic demonstration and endoscopic removal. Am J Gastroenterol 1990; 85: 1507-11.
- 23. Yasuda I, Tomita E, Nagura K, Nishigaki Y, Yamada O, Kachi H. Endoscopic removal of granular cell tumors. Gastrointest Endosc 1995;41:163-7
- Fotiadis C, Manolis EN, Troupis TG, Gorgoulis VG, Sechas MN. Endoscopic resection of a large granular cell tumor of the esophagus. J Surg Oncol 2000; 75: 277-9.
- 25. Norberto L, Urso E, Angriman I, Ranzato R, Erroi F, Marino S, Tosato S, Ruffolo C, D'Amico DF. Yttrium-aluminum-garnet laser therapy of esophageal granular cell tumor. Surg Endosc 2002; 16: 361-2.
- 26. Maccarini MR, Michieletti G, Tampieri I, Triossi O, Bertinelli E, Casetti T. Simple endoscopic treatment of a granular-cell tumor of the esophagus. Endoscopy 1996; 28: 730-1.