Ventricular Dysrhythmia Caused By Inadvertent IV Epinephrine Administration

Yanlışlıkla IV Epinefrin Uygulamasına Bağlı Ventriküler Disritmi

Umut Çakır¹, Özlem Yiğit², Can Akyol¹, Neslihan Sayraç³, Ömer Faruk Karakoyun¹

ABSTRACT

This case describes a 38-year-old man who presented with an acute anaphylactic reaction occurred after intramuscular penicillin injection. He was erroneously given 0.5 mg (1:1000) intravenous (IV) epinephrine and revealed severe chest pain with a wide complex tachycardia seen on ECG. This case is an example of ventricular dysrhythmia occurred following inadvertent IV administration of epinephrine and illustrates a potential danger when the medication dosed incorrectly for anaphylaxis.

Key words: Anaphylaxis, intravenous epinephrine, ventricular dysrhythmia

ÖZET

sunumunda, intramuskuler olgu enjeksiyonu sonrası akut anaflaktik reaksiyon gelişen 38 yaşında bir erkek hasta sunulmuştur. Hastaya yanlışlıkla 0.5 mg (1:1000) epinefrin intravenoz olarak uygulanmış , sonrasında akut gelişen ciddi göğüs ağrısı ve EKG' de geniş kompleks taşikardi gözlenmiştir. Bu olgu ile, epinefrin İV yanlış doz uygulanmasının ortaya çıkardığı ventrikuler disritmi örneği ile anaflaksi için epinefrin uygulamasının potansiyel tehlikelerine dikkat çekmek amaçlanmaktadır.

Anahtar Kelimeler: Anaflaksi, intravenöz epinefrin, ventriküler disritmi

Received: June 15, 2019

Accepted: June 29 2019

<u>Corresponding Author:</u> Ozlem Yigit Ass Prof Address: Akdeniz University Faculty of Medicine Department of Emergency Medicine, Antalya, Turkey Phone: +904122580060 E-mail: ozlemyigit@akdeniz.edu.tr

¹ Antalya Training and Research Hospital, Emergency Medicine Clinic, Antalya, Turkey

² Akdeniz University Faculty of Medicine Department of Emergency Medicine, Antalya, Turkey

³ Antalya Atatürk Hospital, Emergency Medicine Clinic, Antalya, Turkey

Introduction

Anaphylaxis has been defined clinically as reactions that range from mild simple urticaria to life-threatening hypotensive shock (1). The initial clinical presentation may be simple; however anaphylaxis occurs as a continuum, so that there is significant potential for rapid progression to a severe fatal reaction (1,2). It is often impossible to predict the ultimate severity of an anaphylactic episode at the time of onset (1). Early administration of intramuscular (IM) epinephrine reduce the severity of the acute episode (1). Epinephrine is available in different doses and concentrations for delivery by different routes, and for different indications. The differences can lead to life-threatening medication errors (3).

We present a patient in whom ventricular dysrhythmia occurred following inadvertent IV administration of epinephrine for an anaphylactic reaction.

Case

A 38-year-old man with sore throat was diagnosed to have streptococcal pharyngitis and was ordered IM penicillin for treatment in a primary care clinic. After injecting penicillin intramuscularly, he had complained of lightheadedness and dyspnea. The blood pressure was decreased at 80/40 mmHg. The treating physician had considered 'possible anaphylaxis' for these symptoms and decided to give epinephrine to the patient. In addition to other medications administered, he was erroneously given 0.5 mg (1:1000) intravenous (IV) epinephrine. The drug administration order was given only verbally and the nurse had understood the order wrong, and had given epinephrine IV instead of the requested IM injection. Few seconds after IV epinephrine administration; the patient immediately developed severe chest pain, palpitations, high blood pressure. The electrocardiogram (ECG) revealed wide complex tachycardia (Fig. 1). The symptoms and wide complex tachycardia were resolved spontaneously after few minutes except chest pain. He was referred to our emergency department for further investigation and observation.

At the arrival, there was still ongoing chest pain, however the vital signs and the physical examination was within normal ranges. The ECG revealing normal sinus rhythm without any ischemic changes. The troponin I level was found high (0.3 ng/ml, upper limit of normal testing was 0.06 ng/ml) for this reason he was consulted with cardiology clinic and hospitalized for observation. Transthoracic echocardiogram showed normal cardiac contractility and normal wall motion. The troponin levels were not elevated so much and no recurrent dysrhythmia was occurred. The

patient refused coronary angiography, and he was discharged from the hospital without any sequela.

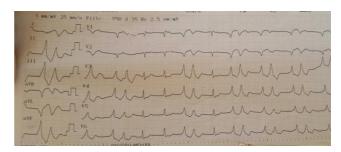

Figure 1: Electrocardiographic rhythm strip showing ventricular tachycardia after intravenous administration of adrenaline

Discussion

Anaphylaxis are usually sudden in onset and can progress in severity over minutes to hours and become life threatening (4). All current guidelines recommend that the first-line use of IM epinephrine for the standard care of anaphylaxis (1,3). Delaying administration of epinephrine has been associated with increased risk of fatality (1).

Epinephrine reverses the symptoms of anaphylaxis by its effects on alpha and beta adrenoreceptors. The alpha adrenergic effects reverse peripheral vasodilation, hypotension and also reduces mucosal edema. The beta adrenergic properties of epinephrine cause bronchodilation, increase myocardial output and contractility, and supresses the release inflammatory mediators (2).

There are no absolute contraindications to the use of epinephrine for anaphylaxis (5).

and serious adverse effects are very rare when it is administered at the appropriate IM doses (1). IM injection into the anterolateral thigh is the preferred route of administration and attains higher plasma levels more quickly than subcutaneous administration (2). The dose is 0.01 mg/kg of a 1:1000 (1 mg/mL) solution to a maximum of 0.5 mg in adults or 0.3 mg in children (1). The transient anxiety, pallor, palpitations, and tremor experienced after administration of adrenaline. These symptoms are uncommon after an intramuscular injection (6).

IV epinephrine can also be used for anaphylaxis, however this route should only be administered in profoundly hypotensive patients or patients in cardiac or respiratory arrest who have failed to respond to IV volume replacement and IM doses of epinephrine (2,3). Intravenous epinephrine in patients with adequate circulation may cause life-threatening hypertension, myocardial ischemia, and arrhythmias (5). However, most adverse events with epinephrine use occur when it is given in i.v. high doses or rapid infusion rates (1). Elderly patients and patients with

known ischemic heart disease or hypertension are those particularly at risk (7).

Because of the potential for cardiovascular adverse events, IV epinephrine should be considered in the use of a highly diluted solution (1 in 10 000) and is infused at a rate of $1\mu g/min$, with monitoring of heart rate, blood pressures, pulse oximetry and electrocardiography (3, 7).

The causes of these errors were attributed to inadequate physician knowledge about the appropriate dose and/or route, complicated dose calculations involving ratios, stressful working environment especially in ED, multiple patients to care for simultaneously and miscommunication physicians and nurses (3). Errors can also occur with infusion pump malfunction in the setting of continuous infusion (8). A retrospective review of patients admitted with anaphylaxis over a 5-year period identified a 2.4% incidence of potentially life-threatening complications from inappropriate epinephrine administration (9). The high frequency of medication error usually occurs in children (10).

The miscommunication error between the physician and nurse caused the adverse events in our patient. Fortunately, the wide complex tachycardia and the symptoms were resolved spontaneously after few minutes and the patient was discharged from the hospital without any sequel.

Conclusion

quidelines recommend IM injection epinephrine as the first-line medication of choice in anaphylaxis and there are no absolute contraindications for its usage. Epinephrine can be associated serious cardiac side effects, if administered in an incorrect route or dose. Serious adverse effects are very rare when it is administered at the appropriate IM doses. Because of epinephrine is a 'high-alert' medication, therefore physicians should verify the order, dose, concentrations prior the administration and adequate communication between physicians and nurses especially stressful working environment.

References

- 1. Nowak R, Farrar JR, Brenner BE, et. al. Customizing anaphylaxis guidelines for emergency medicine. J Emerg Med. 2013 Aug;45(2):299-306
- 2. Kemp SF, Lockey RF, Simons FER. World Allergy Organization ad hoc Committee on Epinephrine in Anaphylaxis. Epinephrine: the drug of choice for anaphylaxis. A statement of the World Allergy Organization. Allergy 2008;63:1061–70.
- 3. Wood JP, Traub SJ, Lipinski C. Safety of epinephrine for anaphylaxis in the emergency setting. World J Emerg Med. 2013;4(4):245-51.)

- 4. Campbell RL, Li JT, Nicklas RA, Sadosty AT; Members of the Joint Task Force; Practice Parameter Workgroup. Emergency department diagnosis and treatment of anaphylaxis: a practice parameter. Ann Allergy Asthma Immunol. 2014 Dec;113(6):599-608
- 5. Muraro A, Roberts G, Worm M, et, al. EAACI Food Allergy and Anaphylaxis Guidelines Group. Anaphylaxis: Guidelines from the European Academy of Allergy and Clinical Immunology. Allergy. 2014 Aug;69(8):1026-45
- 6.McLean-Tooke AP, Bethune CA, Fay AC, Spickett GP. Adrenaline in the treatment of anaphylaxis: what is the evidence? BMJ. 2003 Dec 6;327(7427):1332-5.
- 7. McLean-Tooke APC, Bethune CA, Fay AC, Spickett GP. Adrenaline in the treatment of anaphylaxis: what is the evidence? BMJ volume 327 6 December 2003
- 8. Hahn IH, Schnadower D, Dakin RJ, Nelson LS. Cellular phone interference as a cause of acute epinephrine poisoning. Ann Emerg Med. 2005;46(3):298-9
- g. Kanwar M, Irvin CB, Frank JJ, Wber K, Rosman H. Confusion about epinephrine dosing leading to iatrogenic overdose: a lifethreatening problem with a potential solution. Ann Emerg Med. 2010;55:341-344
- 10. Benkelfat R. Medication errors in the management of anaphylaxis in a pediatric emergency department. The Journal of Emergency Medicine, Vol. 45, No. 3, Pp. 419–425, 2013