Complications in digital subtraction angiography: initial three years of experience

Dijital substraksiyon anjiografide komplikasyonlar: ilk üç yıllık deneyim

Serkan Civlan, Berk Burak Berker, Fatih Yakar, Eylem Teke, Mehmet Erdal Coşkun

Posted date:13.12.2023 Acceptance date:20.12.2023

Abstract

Purpose: In this study, we describe the complications we encountered during digital subtraction angiographies (DSA) in our initial three years of experience and evaluate the risk factors in our patient population.

Materials and methods: A series of 507 patients with different pathological processes were diagnosed via DSA in our institution from April 2019 through May 2022 and were retrospectively evaluated. During DSA, the date of the procedure, patient age, gender, comorbidities, catheter types, number of catheters used, and all procedure-related complications were recorded, even if they did not cause any neurological sequelae. Complications were categorized as neurological, non-neurological, or local.

Results: Our study included a total of 507 patients. Of these, 256 (50.5%) were male, and 251 (49.5%) were female. The mean age of patients was 49.2 years (range 5-91). The most preexisting comorbidity in patients was hypertension (22.5%). Of 507 patients, a total of 10 patients had either a neurological complication, radiological complication, or angio-site-related complication, and the overall rate of complications was 0.02%. In 6 patients with neurological complications, 3 (0.6%) had permanent neurological deficits, and 3 (0.6%) had transient deficits. In 4 patients with non-neurological complications, asymptomatic vasospasms were encountered in two cases; internal carotid artery (ICA) dissection was experienced in one case, and scrotal hematoma was observed in one case.

Conclusion: Complications following DSA are rare but must be minimized with knowledge of the characteristics of the patients and determining the proper indication. Although the risk is low, complications such as thromboembolism can cause permanent neurological deficits and even death.

Keywords: Digital subtraction angiography, neurological complication, non-neurological complication, catheter, vasospasm.

Civlan S, Berker BB, Yakar F, Teke E, Coskun ME. Complications in digital subtraction angiography: initial three years of experience. Pam Med J 2023;16:227-235.

Öz

Amaç: Bu çalışmada ilk üç yıllık deneyimimiz boyunca dijital substraksiyon anjiyografilerde (DSA) karşılaştığımız komplikasyonlar anlatılmış olup, hasta popülasyonumuzdaki risk faktörleri değerlendirilmiştir.

Gereç ve yöntem: Kurumumuzda Nisan 2019'dan Mayıs 2022'ye kadar farklı patolojilere sahip 507 hastaya DSA işlemi uygulandı ve sonuçlar retrospektif olarak değerlendirildi. Anjiyografi sırasında herhangi bir nörolojik sekel saptanmasa bile işlem tarihi, hastanın yaşı, cinsiyeti, yandaş hastalıkları, kateter tipleri, kullanılan kateter sayısı ve işleme bağlı tüm komplikasyonlar kaydedildi. Komplikasyonlar nörolojik, nörolojik olmayan veya lokal olarak kategorize edildi.

Bulgular: Çalışmamıza toplam 507 hasta dahil edildi. Hastaların 256'sı (%50,5) erkek, 251'i (%49,5) kadın olmakla beraber, ortalama yaşı 49,2 (5-91 arası) olarak saptandı. Primer patolojilere en çok eşlik eden hastalığın hipertansiyon olduğu görüldü (%22,5). 507 hastadan toplam 10 hastada nörolojik komplikasyon, radyolojik komplikasyon veya anjiyo bölgesine bağlı komplikasyon görüldü ve genel komplikasyon oranı %0,02 olarak bulundu. Nörolojik komplikasyon gelişen 6 hastanın 3'ünde (%0,6) kalıcı nörolojik defisit, 3'ünde (%0,6) ise geçici nörolojik defisit saptandı. Nörolojik olmayan komplikasyon gelişen 4 hastada iki olguda asemptomatik vazospazm, bir olguda internal karotid arter (İKA) diseksiyonu, bir olguda skrotal hematom gözlendi.

Sonuç: Dijital substraksiyon anjiografi esnasında komplikasyonlarla nadir olarak karşılaşılsa bile hastaların özelliklerinin bilinmesi ve uygun endikasyonun belirlenmesi ile komplikasyon oranı en az seviyeye indirilebilir. Risk oranının düşük olmasına ragmen tromboembolizm gibi komplikasyonlar kalıcı nörolojik defisitlere ve hatta ölüme neden olabilir.

Serkan Civlan, Asst. Prof. Pamukkale University, School Medicine, Department of Neurosurgery, Denizli, Türkiye, e-mail: serkancivlan@hotmail.com (https://orcid.org/0000-0001-8915-8186) (Corresponding Author)

Berk Burak Berker, M.D. Pamukkale University, School Medicine, Department of Neurosurgery, Denizli, Türkiye, e-mail: bburakberker@gmail.com (https://orcid.org/0009-0007-9178-3758)

Fatih Yakar, Assoc. Prof. Pamukkale University, School Medicine, Department of Neurosurgery, Denizli, Türkiye, e-mail: yakarneurosurgery@gmail.com (https://orcid.org/0000-0001-7414-3766)

Eylem Teke, Prof. Pamukkale University, School Medicine, Department of Neurology, Denizli, Türkiye, e-mail: edegirmenci20@gmail.com (https://orcid.org/0009-0002-1398-5753)

Mehmet Erdal Coşkun, Prof. Pamukkale University, School Medicine, Department of Neurosurgery, Denizli, Türkiye, e-mail: ercoskun@yahoo.com (https://orcid.org/0000-0002-2816-0722)

Anahtar kelimeler: Dijital substraksiyon anjiografi, nörolojik komplikasyon, nörolojik olmayan komplikasyon, kateter, vazospazm.

Civlan S, Berker BB, Yakar F, Teke E, Coşkun ME. Dijital substraksiyon anjiografide komplikasyonlar: ilk üç yıllık deneyim. Pam Tıp Derg 2023;16:227-235.

Introduction

Efforts to visualize the vessels in the human body began with the discovery of X-rays by Roentgen [1]. In 1895, Haschek and Lindenthal obtained radiographs of blood vessels in cadavers. Afterward, Barberish and Hirsh began to visualize the arterial and venous system of the arm in 1923. Later, using a similar technique to Barberish and Hirsh, Brooks envisioned the blood circuit of legs [2, 3]. Finally, human intracranial circulation was successfully visualized by Egas Moniz in 1927 by using a radiopaque contrast agent [4]. Since then, with the improvements in catheterization techniques, injectors, subtraction, magnification and techniques, cerebral digital subtraction angiography (DSA) has been widely used to diagnose vascular abnormalities and cerebral pathologies and has become the gold standard imaging method to assess vascular pathologies [1, 5-11]. Although DSA was accepted as a safe way to visualize the cerebral vascular system, it is an invasive diagnostic tool and can cause complications [12].

The most severe complications caused by DSA are related to the neurological system. Although most neurological complications are transient, permanent neurological deficits can be seen because of cerebral infarction, and even death can be seen [13-17]. Large prospective series shows that permanent neurological complication rates change between %0.1-1.3 [18, 19]. Besides neurological complications, systemic and local complications such as contrast-induced allergy, contrast nephropathy, entrance side hematoma, amnesia, femoral artery occlusions, arterial dissections, or infections may seriously affect patients [15, 20-22].

In this study, we describe the complications we encountered during diagnostic cerebral angiographies during our initial three years of experience and evaluate the risk factors in our patient population.

Materials and methods

Patient data and outcome assessment

A series of 507 patients with different pathological processes were diagnosed via DSA in our institution from April 2019 through May 2022 and were retrospectively evaluated. The study did not include patients undergoing angiography as a part of interventional therapeutic procedures.

All patients underwent a detailed neurological examination at admission, during the DSA procedure, discharge, and follow-up. During the angiography, the date of the procedure, patient age, gender, comorbidities, and all procedure-related complications were recorded, even if they did not cause any neurological sequelae. Complications were evaluated as follows: neurological complications such as thromboembolism, intracranial hemorrhage, or ischemia, which generates new neurological signs or symptoms or worsening of preexisting deficit after the procedure; non-neurological complications which are radiologically revealed, such as asymptomatic vasospasm or dissection and local complications such as groin hematoma which are related to the puncture site.

Written informed consent was obtained from patients, implying that their medical records and images could be used for research in the future. The study was approved according to the ethical standards of the Declaration of Helsinki.

DSA technique

All angiographies were performed with the patient under local anesthesia or sedation via the femoral approach using Siemens Artis Zee monoplane angiography unit. Oxygen saturation and blood pressure levels were measured continuously. In our daily practice, internal carotid and vertebral arteries were selectively catheterized. Common carotid artery injections were performed before the selective catheterization. Selective catheterization was

not performed in the presence of severe arterial stenosis or plaque. 5F catheters were routinely used for adult patients and 4F catheters for children.

A non-ionic contrast agent (Omnipaque 300, GE Healthcare) was used in all procedures. Two-dimensional diagnostic images were obtained using hand injections, but three-dimensional DSA images were obtained with pump injections. Catheters were intermittently flushed by hand with heparinized saline. At the end of the procedure, hemostasis was achieved by manual compression for 15-20 minutes. A 5 kg sandbag placed over the femoral artery puncture site in the leg and remain there for 6 hours. The patients were followed immobile for 6 hours.

Statistical analysis

Statistical analysis was performed to identify relations between preexisting comorbidities, indications for DSA, number of catheters, catheter types, and complications. SPSS 25.0 program (IBM SPSS statistics 25 software (Armonk, NY: IBM Corp.) was used for analyses. Mann Whitney U test was used to compare the ages of patients. The Spearman Chi-Square test

evaluated the distribution among the categorical variables. A statistically significant value was taken as p<0.05.

Results

Our study included a total of 507 patients. Of these, 256 (50.5%) were male, and 251 (49.5%) were female. The mean age of patients was 49.2 years (range 5-91). The most preexisting comorbidity in patients diagnosed with DSA was hypertension (22.5%), followed by diabetes mellitus (8.1%). Demographic features and systemic disease of the patients are listed in Table 1.

Of the 507 patients, the most common indication for the diagnostic DSA procedure was subarachnoid hemorrhage (SAH) (21.7%), and to confirm and evaluate the aneurysms detected in magnetic resonance imaging (MRI) or computerized tomography angiography (CTA) (21.7%). In 15 patients, a Simmons 1 catheter (SIM 1); in 277 patients, a Simmons 2 catheter (SIM 2); in 329 patients, a vertebral catheter; and in 20 patients, a head-hunter catheter was used. Single catheters were used in 393 patients (77.5%), and more than one catheter was used in 114 patients (22.5%).

Table 1. Demographic data and comorbidities of the population

| Demographic data | | Number of patients with comorbidities | Rate of comorbidities in all patients (%) | |
|---------------------------------------|--------|---------------------------------------|---|--|
| Age | | 49.2±17.49 | | |
| Male | | 256 | 50.5 | |
| Gender | Female | 251 | 59.1 | |
| Diabetes Mellitus | | 41 | 8.1 | |
| Hypertension | | 114 | 22.5 | |
| Thyroid Dysfunction | | 16 | 3.2 | |
| Chronic Obstructive Pulmonary Disease | | 6 | 1.2 | |
| Cardiovascular Disease | | 22 | 4.3 | |
| Hypercholesterolemia | | 10 | 2.0 | |
| Malignity | | 11 | 2.2 | |
| Others | | 12 | 2.4 | |

Procedural complications

Of 507 patients, a total of 10 patients had either a neurological complication, radiological complication, or angio-site-related complication, and the overall rate of complications was 0.02%. Complications were seen in five males and five females. The mean age of the patients who encountered complications was 48.90±9.06. Only 30% of the patients with complications have comorbidities, which are mostly hypertension (30%), and the SIM 2 catheter was used in 80% of the patients with complications.

In 6 patients, neurological complications occurred. Of those six patients, 3 (0.6%) had permanent neurological deficits, and 3 (0.6%) had transient deficits. One patient had aphasia, which was improved 2 hours later; one had generalized tonic-clonic seizure; and one had left hemiparesis, which was dissolved one week later. Permanent neurological deficits were

caused by thromboembolism, and one patient with MCA thromboembolism died 21 days after the procedure.

with non-neurological In 4 patients complications, three were included complications shown radiologically. Asymptomatic vasospasms were encountered in two cases, and vasospasms were resolved after nimotop injection. In one patient, internal carotid artery (ICA) dissection was encountered (Figure 1). However, the flow was not limited due to dissection. Aspirin was given to the patient, and no neurological symptom was seen. In one case, scrotal hematoma was observed after DSA, which was included in angio-site-related complications. One month later, it was observed that the hematoma had resolved. SIM 2 catheter was used in 80% of the patients with complications. Detailed information regarding the characteristics of the patients with complications is summarized in Table 2.

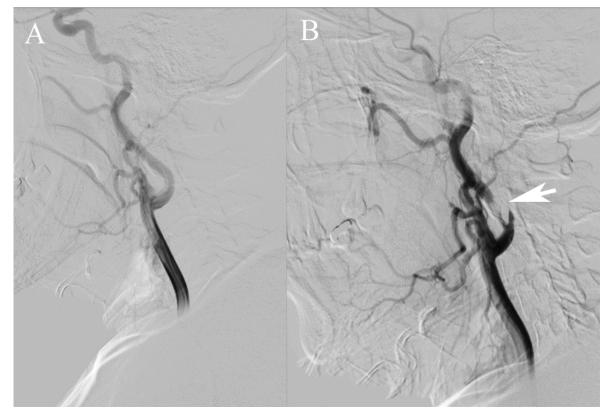

Figure 1. Following common carotid artery injection (A), internal carotid artery (ICA) was catheterized selectively. No pathology was detected following selective ICA injection, but a dissection in the cervical segment of ICA (B) was noticed during rotational imaging performed with the automatic injector. Since it did not cause any neurological deficit, no additional intervention was planned for the patient. The dissection site was indicated by an arrow

Table 2. Characteristics of patients with complications

| Case | , | | | , | | 1 | No. Of | ; | Type of |
|------|-----|--------|--|------------|-------------------------------------|---------------------------|------------------|--|--------------------|
| No | Age | Gender | Age Gender Comorbidity Anesthesia Indication | Anesthesia | Indication | Catheter Type | Catheter Used | Catheter Complication Used | Complication |
| - | 63 | Ш | H | Sedation | ІСН | Vertebral | 1 | MCA thromboembolism | Permanent |
| 8 | 52 | ш | | Local | Aneurysm on MRI or CTA | SIM1, SIM 2, vertebral | ဗ | ICA posterior communication segment hromboembolism | Transient |
| က | 54 | Σ | Ė | Local | ІСН | Vertebral, SIM2 | 2 | MCA thromboembolism | Permanent (exitus) |
| 4 | 4 | ш | 1 | Local | SAH | SIM 2 | _ | GTC seizure | Transient |
| 2 | 48 | Σ | | Local | ICH | SIM 2 | ← | Vasospasm | Radiological |
| 9 | 53 | Σ | | Local | Aneurysm clip check | SIM 2 | ← | Scrotal hematoma | Transient |
| 7 | 31 | Σ | | Local | ICA stenosis on MRI or CTA | SIM 2 | ← | Aphasia | Transient |
| œ | 22 | Σ | ı | Local | Stroke etiology | SIM2 | ← | MCA thromboembolism | Permanent |
| 6 | 47 | Щ | 노 | Local | Aneurysm on MRI or CTA | SIM2, vertebral | 2 | ICA dissection | Radiological |
| 10 | 43 | ш | , | Local | ICA stenosis detected on MRI or CTA | Vertebral | — | Vasospasm | Radiological |

HT: Hypertension, MRI: Magnetic Resonance Image, CTA: Computerized Tomography Angiography, ICA: Internal Carotid Artery, MCA: Middle cerebral artery, GTC: Generalized Tonic-Clonic SIM: The Simmons catheter, ICH: Intraparenchymal hematoma, SAH: Subarachnoid hemorrhage

Evaluation of the risk factors for complications

There were differences in the complication rates when they were analyzed for an type, association with age, anesthesia preexisting comorbidities, indication for DSA, and type of catheter used. The complication rate was similar in males (5 of 256, 1.96%) and females (5 of 251, 1.95%), and only hypertension was detected in patients with complications as preexisting morbidity. Gender (p=0.612), age (p=734), and comorbidities were not found to be statistically significant. The patients who underwent DSA to investigate the intracerebral hemorrhage (ICH) had the highest complication rate (9.1%), followed by the ICA stenosis detected on CTA or MRI (6.1%). ICH was associated with an increased risk in the DSA procedure (p=0.024). Although the P-value was insignificant for carotid stenosis (0.099), it can also be associated with an increased risk. Clinical indications for DSA and the rate of all complications are listed in Table 3.

In 5 patients with complications, only SIM2 catheters were used. In 3 patients, multiple catheters were used, including SIM2. In 2 patients, only vertebral catheters were used. Although the relationship of SIM2 catheters with complications is insignificant, its *p*-value is 0.093.

Table 3. Indications for DSA and rate of all complications and *P* values

| Indication for DSA | Number of complications | Total number of angiograms for specified indication | Complication rate (%) | p value |
|-------------------------------|-------------------------|---|-----------------------|---------|
| ICH | 3 | 33 | 9.1 | 0.024 |
| SAH | 1 | 110 | 0.91 | 0.324 |
| Aneurysm on MRI-CTA | 2 | 110 | 1.82 | 0.374 |
| AVM on MRI-CTA | - | 20 | 0 | |
| Check after GKRS for AVM | - | 18 | 0 | |
| Check after the AVM operation | - | 11 | 0 | |
| Venous Angioma on MRI-CTA | - | 17 | 0 | |
| AVF on MR-CTA | - | 4 | 0 | |
| Vasculitis | - | 3 | 0 | |
| ICA dissection on MRI-CTA | - | 10 | 0 | |
| ICA stenosis on MRI or CTA | 2 | 33 | 6.1 | 0.099 |
| Check after Aneurysm clipping | 1 | 32 | 3.1 | 0.482 |
| Check after EVT | - | 34 | 0 | |
| Transient ischemic attack | 1 | 27 | 3.7 | 0.424 |
| Planning for GKRS | - | 24 | 0 | |
| Tumor Evaluation | - | 5 | 0 | |
| Others | - | 16 | 0 | |
| Total | 10 | 507 | 1.97 | |

MRI: Magnetic Resonance Image, CTA: Computerized Tomography Angiography, AVM: Arteriovenous Malformation, AVF: Arteriovenous fistula ICA: Internal Carotid Artery, EVT: Endovascular Treatment, GKRS: Gamma Knife Radiosurgery, DSA: Digital Subtraction Angiography ICH: Intraparenchymal hematoma, SAH: Subarachnoid hemorrhage

Discussion

DSA is essential for diagnosing and evaluating intracranial vascular pathologies and tumors [18, 23]. Advancements in the catheter designs, contrast media, technical experience, and injection methods, complication rates continued to decrease [12, 24]. Although noninvasive imaging modalities such as MRI or CTA have reduced the use of DSA, these modalities had limitations as primary diagnostic tools in patients with SAH. Since the studies demonstrate that DSA can identify the lesion that causes SAH, in 4%-14% of patients with negative findings in CTA [6, 7] and the small vascular abnormalities cause intraparenchymal hematoma can be masked by the mass effect and hyperintensity of the hematoma [25], we performed diagnostic DSA for all patients with the suspected vascular pathologies which were detected on CTA or MRI.

In our series, the rate of neurologic complications associated with DSA was 1.2% (0.6% permanent; 0.6% transient). Our rate of permanent neurological disability is slightly higher than the other studies [12, 14, 19, 20]. This finding was expected as the numbers in this single-center experience need to be more significant to show similar results for the other studies and because of initial experiences in DSA. Dawkins et al. [15] show that ICH and SAH were associated with an increased risk of complications. In our study, the indication for DSA was ICH for the three patients with complications. Specific clinical and procedural factors are associated with an increased risk of complication. Studies define that patients with older age, coronary artery disease, peripheral arterial disease, or hypertension were also at high risk of complications during DSA procedures [19, 20, 26, 27]. Although the patient's age, gender, and comorbidities were not found significant, hypertension was the most common comorbidity, which was seen in our patients with complications.

Ischemic stroke and carotid stenosis were reported as risk factors in cerebral angiography [20, 26, 27]. Cloft et al. [28] defined that the neurological complication rate is higher for the patients investigated due to ischemic stroke compared to patients with SAH, aneurysm, or arteriovenous malformation (AVM). In our study,

one patient with stroke etiology was evaluated with DSA, and MCA thromboembolism occurred as a complication with permanent neurological deficit. Besides being a risk factor, acute ischemic stroke is one the most severe complications that occur during DSA and is primarily caused by thromboembolism. It may be caused by multiple attempts to visualize stenotic vessels due to atherosclerotic plaque and plaque disruption by catheter or wire [12, 14, 26]. Also, a thrombus can form inside the catheters, or a hydrophilic coating can be formed over the catheter or wire [15, 29, 30]. Thromboembolism was the most devastating complication in our study-three permanent neurological deficits caused by thromboembolism.

Arterial dissections can also cause ischemic symptoms by limiting flow secondary to severe stenosis or occlusion or acting as a source of thromboembolism in DSA procedures. The intima layer of the vessel can be damaged by the manipulation of the catheter or the guidewire, and enlargement of the damaged intima can be seen because of injecting the contrast material under the intima [14, 23, 31]. Besides the interventionist's experience level, the catheter tip applying tension with cardiovascular pulsation against the arterial wall is important because it may damage the intima with the continuous pulsation [15, 31]. We encountered one carotid dissection during DSA procedure. In addition to catheter type, the number of catheters used for patients is important in evaluating the complications. Our study used more than one catheter in three patients with complications. Earnest et al. [13] found a higher correlation between neurological complications and the number of catheters used. Studies define that using smaller, softer catheters may decrease the risk of neurological complication rate [20, 32, 33]. Since only the SIM 2 catheter was used in 50% of our complicated patients, it was observed that this catheter type increased the risk of complications.

We realize that there were potential limitations in our study. Diffusion-weighted images (DWI) were not performed routinely after the DSA procedure. Therefore, subclinical events and silent thromboembolism were missed in our research and not counted as complications. However, subclinical events detected by DWI are much higher than expected, as shown in the

studies [34-36]. Another limitation of the study is that the significance of risk factors could not be demonstrated statistically due to the small sample size. Furthermore, the data analysis and accuracy depended on our clinical follow-up and retrospective evaluations.

In conclusion, complications following DSA are rare but must be minimized with knowledge of the characteristics of the patients and determining the proper indication. Although the risk is low, complications such as thromboembolism can cause permanent neurological deficits and even death. As we know, using non-invasive imaging modalities has decreased the use of DSA, endovascular treatments, and therapeutic catheter-based procedures continuously increasing. In our initial 3-year experience in DSA, we found a 1.2% rate of complications leading to neurological deficits (0.6% permanent; 0.6% transient).

Conflict of interest: No conflict of interest was declared by the authors.

References

- Hoeffner EG, Mukherji SK, Srinivasan A, Quint DJ. Neuroradiology Back to the Future: Brain Imaging. Am J Neuroradiol 2012;33:5-11. https://doi.org/10.3174/ ajnr.A2936
- Antunes JL. Egas Moniz and cerebral angiography. J Neurosurg 1974;40:427-432. https://doi.org/10.3171/ jns.1974.40.4.0427
- 3. Doby T, Moniz E. Angiography and Egas Moniz. 1995:1992. https://doi.org/10.3171/jns.1974.40.4.0427
- Artico M, Spoletini M, Fumagalli L, et al. Egas Moniz: 90 years (1927–2017) from cerebral angiography. Front Neuroanat 2017;11:1-6. https://doi.org/10.3389/fnana.2017.00081
- Alakbarzade V, Pereira AC. Cerebral catheter angiography and its complications. Pract Neurol 2018;18:393-398. https://doi.org/10.1136/ practneurol-2018-001986
- Bechan RS, van Rooij SB, Sprengers ME, et al. CT angiography versus 3D rotational angiography in patients with subarachnoid hemorrhage. Neuroradiology 2015;57:1239-1246. https://doi. org/10.1007/s00234-015-1590-9
- Heit JJ, Pastena GT, Nogueira RG, et al. Cerebral angiography for evaluation of patients with CT angiogram-negative subarachnoid hemorrhage: an 11year experience. Am J Neuroradiol 2016;37:297-304. https://doi.org/10.3174/ajnr.A4503

- Arıcı M, Civlan S, Yakar F. Diagnostik Serebral Anjiografi.
 Durmaz r, Editör. Subaraknoid Kanama ve Serebral Anevrizmalar. 1. Baskı. Ankara: Türkiye Klinikleri; 2022. Available at: https://www.turkiyeklinikleri.com/ article/en-diagnostik-serebral-anjiografi-101573.html. Accessed December 12, 2022
- Civlan S, Yakar F, Coskun ME, Sato K. Endovascular occlusion of giant serpentine aneurysm: a case report and literature review. J Cerebrovasc Endovasc Neurosurg 2022;24:51-57. https://doi.org/10.7461/ jcen.2022.E2021.06.003
- Egemen E, Yakar F, Civlan S, Güngör O, Akçay G. Spontaneous intracranial internal carotid artery dissection in an adolescent after heavy exercise. Child's Nerv Syst 2021;37:2959-2961. https://doi. org/10.1007/s00381-021-05334-1
- Yakar F, Elbir Ç, Civlan S, et al. Flow diverter stent treatment for unruptured supraclinoid segment internal carotid artery aneurysms: a Turkish multicenter study. Neurosurg Focus 2023;54:e1-7. https://doi. org/10.3171/2023.2.FOCUS22649
- Kaufmann TJ, Huston J, Mandrekar JN, Schleck CD, Thielen KR, Kallmes DF. Complications of diagnostic cerebral angiography: evaluation of 19 826 consecutive patients 1. Radiology 2007;243:812-819. https://doi. org/10.1148/radiol.2433060536
- Earnest F, Forbes G, Sandok BA, et al. Complications of cerebral angiography: prospective assessment of risk. Am J Roentgenol 1984;142:247-253. https://doi. org/10.2214/ajr.142.2.247
- Olivecrona H. Complications of cerebral angiography. Neuroradiology 1977;14:175-181. https://doi. org/10.1007/BF00496981
- Dawkins AA, Evans AL, Wattam J, et al. Complications of cerebral angiography: a prospective analysis of 2,924 consecutive procedures. Neuroradiology 2007;49:753-759. https://doi.org/10.1007/s00234-007-0252-y
- Feild JR, Robertson JT, Desaussure RL. Complications of cerebral angiography in 2,000 consecutive cases. J Neurosurg 1962;19:775-781. https://doi.org/10.3171/ jns.1962.19.9.0775
- Fifi JT, Meyers PM, Lavine SD, et al. Complications of modern diagnostic cerebral angiography in an academic medical center. J Vasc Interv Radiol 2009;20:442-447. https://doi.org/10.1016/j.jvir.2009.01.012
- Hoffman CE, Santillan A, Rotman L, Gobin YP, Souweidane MM. Complications of cerebral angiography in children younger than 3 years of age: clinical article. J Neurosurg Pediatr 2014;13:414-419. https://doi.org/10.3171/2013.12.PEDS13172
- Mani RL, Eisenberg RL, McDonald EJ, Pollock JA, Mani JR. Complications of catheter cerebral arteriography: analysis of 5,000 procedures. 1. Criteria and incidence. Am J Roentgenol 1978;131:861-865. https://doi.org/10.2214/ajr.131.5.861

- Dion JE, Gates PC, Fox AJ, Barnett HJ, Blom RJ. Clinical events following neuroangiography: a prospective study. Stroke 1987;18:997-1004. https:// doi.org/10.1161/01.STR.18.6.997
- Waugh JR, Sacharias N. Arteriographic complications in the DSA era. Radiology 1992;182:243-246. https:// doi.org/10.1148/radiology.182.1.1727290
- Oneissi M, Sweid A, Tjoumakaris S, et al. Accesssite complications in transfemoral neuroendovascular procedures: a systematic review of incidence rates and management strategies. Oper Neurosurg 2020;19:353-363. https://doi.org/10.1093/ons/opaa096
- Thiex R, Norbash AM, Frerichs KU. The safety of dedicated-team catheter-based diagnostic cerebral angiography in the era of advanced noninvasive imaging. Am J Neuroradiol 2010;31:230-234. https:// doi.org/10.3174/ajnr.A1803
- Grzyska U, Freitag J, Zeumer H. Selective cerebral intraarterial DSA. Complication rate and control of risk factors. Neuroradiology 1990;32:296-299. https://doi. org/10.1007/BF00593048
- Wong GKC, Siu DYW, Ahuja AT, et al. Comparisons of DSA and MR angiography with digital subtraction angiography in 151 patients with subacute spontaneous intracerebral hemorrhage. J Clin Neurosci 2010;17:601-605. https://doi.org/10.1016/j.jocn.2009.09.022
- Willinsky RA, Taylor SM, TerBrugge K, Farb RI, Tomlinson G, Montanera W. Neurologic complications of cerebral angiography: prospective analysis of 2,899 procedures and review of the literature. Radiology 2003;227:522-528. https://doi.org/10.1148/ radiol.2272012071
- Heiserman JE, Dean BL, Hodak JA, et al. Neurologic complications of cerebral angiography. AJNR Am J Neuroradiol 1994;15:1401-1411.
- Cloft HJ, Joseph GJ, Dion JE. Risk of cerebral angiography in patients with subarachnoid hemorrhage, cerebral aneurysm, and arteriovenous malformation: a meta-analysis. Stroke 1999;30:317-320. https://doi. org/10.1161/01.str.30.2.317
- Kim DY, Park JC, Kim JK, et al. Microembolism after endovascular treatment of unruptured cerebral aneurysms: reduction of its incidence by microcatheter lumen aspiration. Neurointervention 2015;10:67-73. https://doi.org/10.5469/neuroint.2015.10.2.67
- Hu YC, Deshmukh VR, Albuquerque FC, et al. Histopathological assessment of fatal ipsilateral intraparenchymal hemorrhages after the treatment of supraclinoid aneurysms with the Pipeline Embolization Device. J Neurosurg 2014;120:365-374. https://doi. org/10.3171/2013.11.JNS131599
- Cloft HJ, Jensen ME, Kallmes DF, Dion JE. Arterial dissections complicating cerebral angiography and cerebrovascular interventions. Am J Neuroradiol 2000:21:541-545.

- Kerber CW, Cromwell LD, Drayer BP, Bank WO. Cerebral ischemia. I. Current angiographic techniques, complications, and safety. AJR Am J Roentgenol 1978;130:1097-1103. https://doi.org/10.2214/ajr.130.6.1097
- Eisenberg RL, Bank WO, Hedgcock MW. Neurologic complications of angiography in patients with critical stenosis of the carotid artery. Neurology 1980;30:892-895. https://doi.org/10.1212/wnl.30.8.892
- Krings T, Willmes K, Becker R, et al. Silent microemboli related to diagnostic cerebral angiography: a matter of operator's experience and patient's disease. Neuroradiology 2006;48:387-393. https://doi. org/10.1007/s00234-006-0074-3
- Bendszus M, Koltzenburg M, Burger R, Warmuth Metz M, Hofmann E, Solymosi L. Silent embolism in diagnostic cerebral angiography and neurointerventional procedures: a prospective study. Lancet 1999;354:1594-1597. https://doi.org/10.1016/ S0140-6736(99)07083-X
- Chuah KC, Stuckey SL, Berman IG. Silent embolism in diagnostic cerebral angiography: detection with diffusion-weighted imaging. Australas Radiol 2004;48:133-138. https://doi.org/10.1111/j.1440-1673.2004.01273.x

Ethics committee approval: Permission was obtained from Pamukkale University Non-Interventional Clinical Research Ethics Committee for the study (permission date:10.10.2023, permission number:16).

Authors' contributions to the article

S.C. and F.Y. have constructed the main idea and hypothesis of the study. S.C. and B.B.B. developed the theory and arranged/edited the material and method section. S.C., E.T. and M.E.C. have done the evaluation of the data in the results section. Discussion section of the article was written by S.C., F.Y., E.T. and M.E.C. reviewed, corrected and approved. In addition, all authors discussed the entire study and approved the final version.